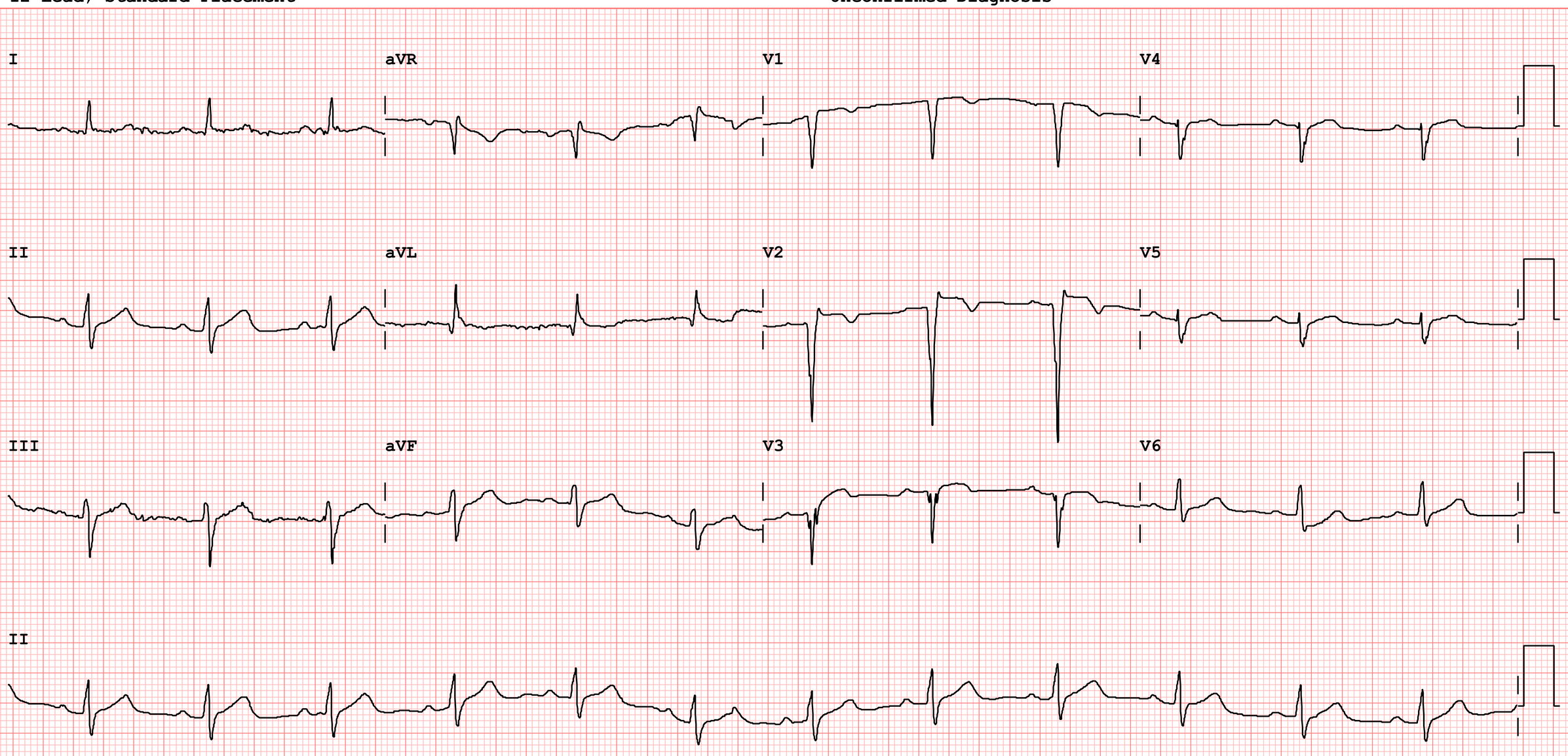
SINGIREDDY SUDHAKARREDDY 10/06/2022 13:07:03

57 Years Male SRINIVASA HEART CENTRE,HNK,WGL.

Rate	75	. SINUS RHYTHM	normal P axis, V-rate 50- 99
RR	800	. ANTEROSEPTAL INFARCT, AGE INDETERMINATE	Q >35mS, T neg, V1-V2
PR	184	. MINIMAL ST ELEVATION, INFERIOR LEADS	ST >0.06mV, II III aVF
QRSD	97	. LATERAL LEADS ARE ALSO INVOLVED	lat Q or ST-T abnormalities
QT	367		
QTcB	410		
QTcF	395		
--AXIS--			
P	29		
QRS	-4		
T	72		

- ABNORMAL ECG -

12 Lead; Standard Placement Unconfirmed Diagnosis



Device: Speed: 25 mm/sec Limb: 10 mm/mV Chest: 10.0 mm/mV F 60~ 0.15-150 Hz 100B CL P?